

# Cementing of lithium disilicate crowns



DR. GIANLUCA PLOTINO  
private dental practice in Rome



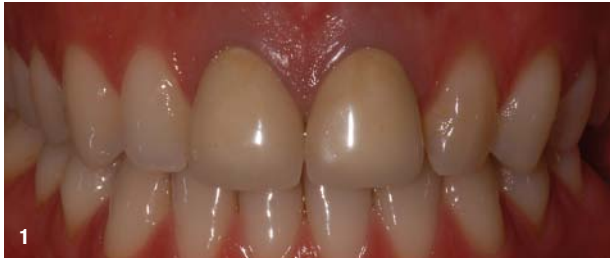

**Fig. 1** Preoperative situation with two aesthetically incongruous crowns on teeth 11 and 21.



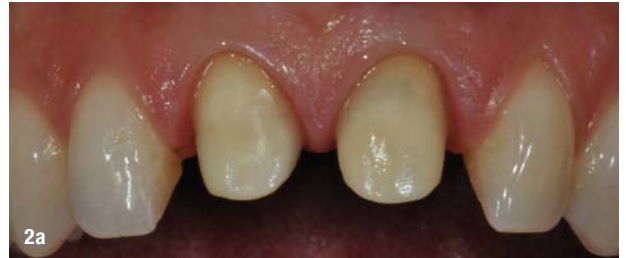

**Fig. 2a** Intraoperative pictures of the abutments prepared and bleached.



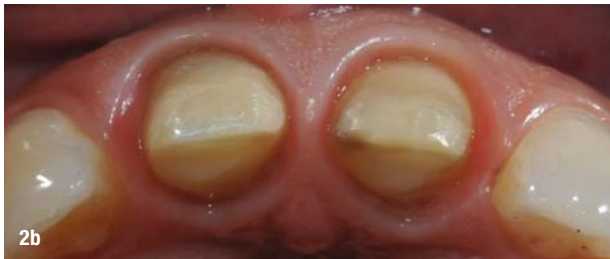

**Fig. 2b** Intraoperative pictures of the abutments prepared and bleached.



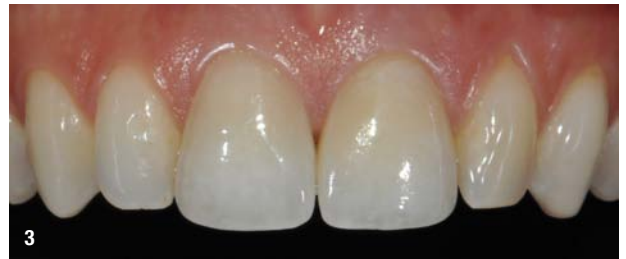

**Fig. 3** The layered lithium disilicate crowns (dental technician Fabrizio Loreti) cemented with Estecem one week after cementing. The easy and effective removal of excess cement from the groove ensures a quick tissue healing.



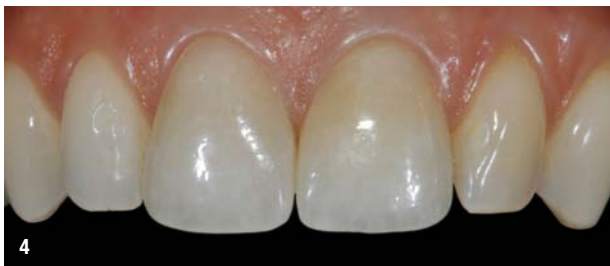

**Fig. 4** Check after 6 months.



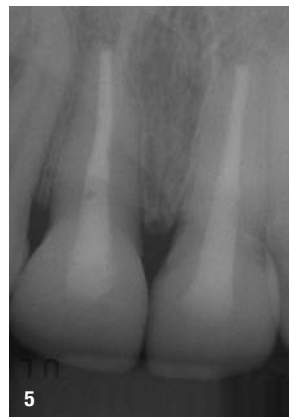

**Fig. 5** X-Ray check after 6 months



**Fig. 6** Estecem Universal used for cementation.

“Tokuyama says

Dr. Gianluca Plotino has been one of the first Italian dentists to have the opportunity to test this new cement.

”