



PROF. JEAN-PIERRE ATTAL
University of Paris Descartes (Paris 5)

Maskage of an enamel lesion

Deep infiltration associated with a small amount of an aesthetic suprananocomposite



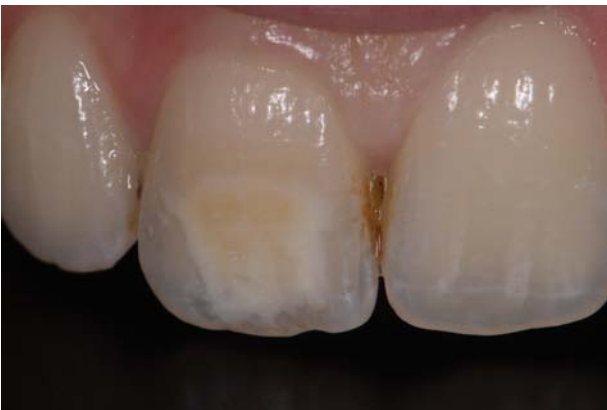

Fig. 1 A central incisor with a white and brown lesion



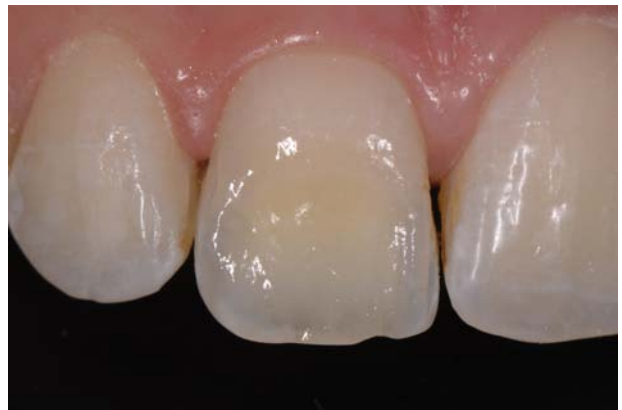

Fig. 2 After deep infiltration with a very low viscous resin (TEGDMA, see Ref. 1), the white lesion has disappeared and the filling of the small loss of substance is needed.



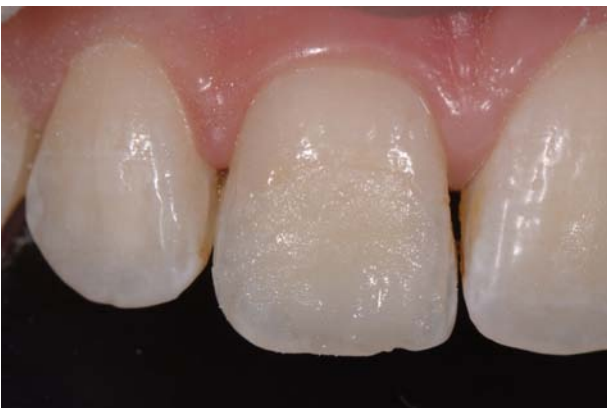

Fig. 3 A small amount of Asteria (Tokuyama) A2B is applied.



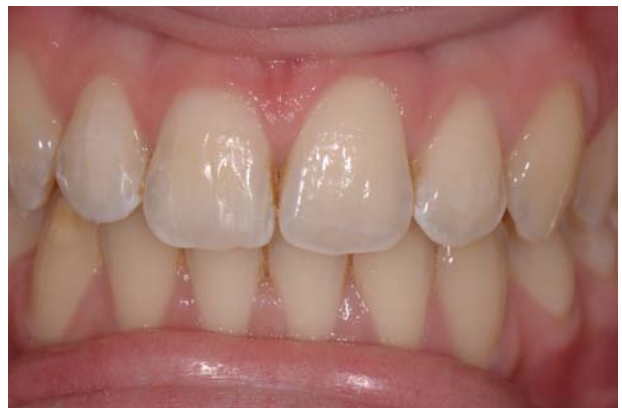

Fig. 4 After polishing, the mimetic effect of Asteria is obvious.

Ref.1 Attal J-P, Atlan A, Denis M, Vennat E, Tirlet G. White spots on enamel: Treatment protocol by superficial or deep infiltration (part 2). Int Orthod. 3 févr 2014.